

Published in final edited form as:

Science. 2011 July 22; 333(6041): 425. doi:10.1126/science.1207313.

Altered Telomeres in Tumors with *ATRX* and *DAXX* Mutations

Christopher M. Heaphy^{1,*}, Roeland F. de Wilde^{1,*}, Yuchen Jiao^{2,*}, Alison P. Klein^{1,3,4}, Barish H. Edil³, Chanjuan Shi⁵, Chetan Bettgowda^{2,6}, Fausto J. Rodriguez¹, Charles G. Eberhart¹, Sachidanand Hebbar¹, G. Johan Offerhaus⁷, Roger McLendon⁸, B. Ahmed Rasheed⁸, Yiping He⁸, Hai Yan⁸, Darell D. Bigner⁸, Sueli Mieko Oba-Shinjo⁹, Suely Kazue Nagahashi Marie⁹, Gregory J. Riggins⁶, Kenneth W. Kinzler², Bert Vogelstein², Ralph H. Hruban^{1,3}, Anirban Maitra^{1,3}, Nickolas Papadopoulos^{2,‡}, and Alan K. Meeker^{1,3,‡}

¹Department of Pathology, The Sol Goldman Pancreatic Cancer Research Center, the Johns Hopkins Medical Institutions, Baltimore, Maryland, USA ²Ludwig Center for Cancer Genetics and Howard Hughes Medical Institutions, Johns Hopkins Kimmel Cancer Center, Baltimore, Maryland, USA ³Department of Oncology, the Johns Hopkins Medical Institutions, Baltimore, Maryland, USA ⁴Department of Epidemiology, Bloomberg School of Public Health, The Johns Hopkins University, Baltimore, Maryland, USA ⁵Department of Pathology, Vanderbilt University, Nashville, Tennessee, USA ⁶Department of Neurosurgery, the Johns Hopkins Medical Institutions, Baltimore, Maryland, USA ⁷Department of Pathology, University Medical Center Utrecht, the Netherlands ⁸The Preston Rober Tisch Brain Tumor Center at Duke, The Pediatric Brain Tumor Foundation Institute and the Department of Pathology, Duke University Medical Center, Durham, North Carolina, USA ⁹Department of Neurology, School of Medicine, University of Sao Paulo, Sao Paulo, Brazil

A recent study of pancreatic neuroendocrine tumors (PanNETs) revealed that 43% harbored inactivating mutations in the *ATRX* or *DAXX* genes (1). The proteins encoded by *ATRX* and *DAXX* interact with one another and play multiple cellular roles, including chromatin remodeling at telomeres, where they are required for the incorporation of the histone variant H3.3 (2–6). Given the potential role of *ATRX* and *DAXX* in modulating telomeric chromatin, we evaluated telomere status in PanNETs in which *ATRX* and *DAXX* mutational status had been determined through Sanger sequencing. Telomere-specific fluorescence in situ hybridization (FISH) revealed that 25 of 41 (61%) PanNETs displayed large, ultrabright telomere FISH signals, a nearly universal feature of the telomerase-independent telomere maintenance mechanism termed alternative lengthening of telomeres (ALT) (Fig. 1) (7). *ATRX* and *DAXX* gene mutations both were significantly correlated with ALT positivity ($P < 0.008$ for each gene). All 19 (100%) PanNETs with *ATRX* or *DAXX* gene mutations were ALT-positive (table S1), whereas 6 of 20 cases without detectable mutations were ALT-positive. Subsequent immunolabeling revealed that each of the six ALT tumors lacking point mutations or insertions or deletions had lost nuclear expression of either *ATRX* or *DAXX* (Fig. 1, fig. S1, and table S1). In contrast, the 16 tumors without ALT showed robust nuclear labeling for both proteins (table S1), and this relationship was statistically significant ($P = 0.012$ and $P = 0.003$, respectively). Thus, there was a perfect correlation between inactivation of *ATRX* or *DAXX* and the ALT phenotype in PanNETs.

[‡]To whom correspondence should be addressed. ameecker1@jhmi.edu (A.K.M.); npapado1@jhmi.edu (N.P.).

*These authors contributed equally to this work.

Supporting Online Material www.sciencemag.org/cgi/content/full/science.1207313/DC1 Materials and Methods SOM Text Figs. S1 to S3 Tables S1 to S4 References (12–23)

[‡]The list of all affiliations is available in the supporting online material.

To ascertain whether *ATRX* and *DAXX* gene mutations might be more generally associated with the ALT phenotype, we examined 439 tumors of other types. We did not identify any *DAXX* mutations but did identify *ATRX* mutations in cancers of the central nervous system (CNS): pediatric glioblastoma multiforme (GBM) (14.3%), adult GBM (7.1%), oligodendrogliomas (7.7%), and medulloblastomas (1.5%) (Fig. 1 and table S2). To determine whether the ALT status of the CNS tumors was correlated with the presence of *ATRX* mutations, we performed telomere FISH on eight *ATRX* mutant cases in which tumor material was available. In each of these eight cases, extremely bright telomeric foci were identified in the neoplastic cells, and immunolabeling showed loss of nuclear expression of *ATRX* (Fig. 1 and table S3). We concurrently performed telomere FISH on 16 cases of the same histologic subtypes without detectable mutations of *ATRX* or *DAXX* and found that none had evidence of abnormal telomere foci.

We also studied the human osteosarcoma cell line U-2 OS because this line was a prototype for delineating the ALT phenotype (8). We found that exons 2 to 19 of *ATRX* were homozygously deleted in these cells, inactivating the gene product and causing a lack of *ATRX* immunolabeling (fig. S2).

There is thus a strong correlation between inactivation of *ATRX* or *DAXX* and the ALT phenotype in unrelated tumor types. Previous evidence suggests that the *ATRX*-*DAXX* complex functions in heterochromatin assembly at repetitive G-rich regions, such as telomeres (3, 5, 6). Furthermore, decreasing *ATRX* or H3.3 in mouse embryonic stem cells results in telomere destabilization and up-regulation of telomere repeat-containing RNA (6, 9–11).

Our results are consistent with a model in which loss of *ATRX*-*DAXX* function impairs the heterochromatic state of the telomeres, perhaps because of reduced levels of H3.3 incorporation, leading to telomere destabilization and increased HR at the telomeres and thereby facilitating the development of ALT.

Supplementary Material

Refer to Web version on PubMed Central for supplementary material.

Acknowledgments

COI Disclosures: N.P., K.W.K., and B.V. are Founding Scientific Advisors of Personal Genome Diagnostics, Incorporated, a company focused on the identification of genetic alterations in human cancer for diagnostic and therapeutic purposes. N.P., K.W.K., and B.V. are members of the Scientific Advisory Board of Inostics, a company that is developing technologies for the molecular diagnosis of cancer. N.P., B.V., and K.W.K. also own stock in Inostics. The authors are entitled to a share of the royalties received by the university on sales of products related to genes described in this manuscript. The terms of these arrangements are being managed by the university in accordance with their conflict-of-interest policies. Johns Hopkins University has filed a patent application relating to the use of *DAXX* and *ATRX* mutations as diagnostic markers. Financial support came from the Caring for Carcinoid Foundation.

References

1. Jiao Y, et al. *Science*. 2011; 331:1199. 10.1126/science.1200609. [PubMed: 21252315]
2. Xue Y, et al. *Proc. Natl. Acad. Sci. U.S.A.* 2003; 100:10635. [PubMed: 12953102]
3. Elsaesser SJ, Allis CD. *Cold Spring Harb. Symp. Quant. Biol.* 2010; 75:27. [PubMed: 21047901]
4. Lewis PW, Elsaesser SJ, Noh KM, Stadler SC, Allis CD. *Proc. Natl. Acad. Sci. U.S.A.* 2010; 107:14075. [PubMed: 20651253]
5. Law MJ, et al. *Cell*. 2010; 143:367. [PubMed: 21029860]
6. Goldberg AD, et al. *Cell*. 2010; 140:678. [PubMed: 20211137]

7. Yeager TR, et al. *Cancer Res.* 1999; 59:4175. [PubMed: 10485449]
8. Bryan TM, Englezou A, Dalla-Pozza L, Dunham MA, Reddel RR. *Nat. Med.* 1997; 3:1271. [PubMed: 9359704]
9. Wong LH, et al. *Genome Res.* 2010; 20:351. [PubMed: 20110566]
10. Wong LH, et al. *Genome Res.* 2009; 19:404. [PubMed: 19196724]
11. Azzalin CM, Reichenbach P, Khoriauli L, Giulotto E, Lingner J. *Science.* 2007; 318:798. 10.1126/science.1147182. [PubMed: 17916692]

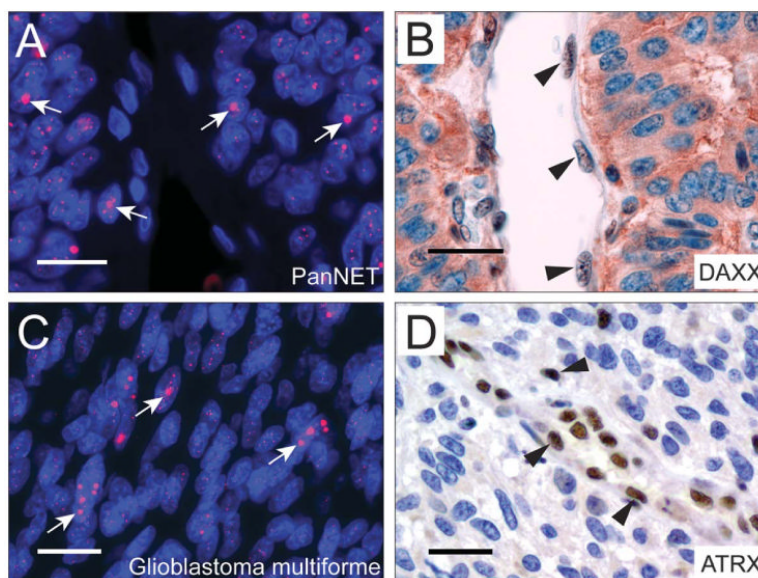

Fig. 1. Representative images of ALT-positive tumors with ATRX or DAXX mutations. **(A)** Example of ALT-positive PanNET. Large, ultrabright telomere FISH signals (red) indicative of ALT are marked (arrows). **(B)** Immunolabeling of the same PanNET shows loss of nuclear DAXX protein in tumor cells. **(C)** Example of ALT-positive GBM. Large, ultrabright telomere FISH signals (red) indicative of ALT are marked (arrows). **(D)** Immunolabeling of the same GBM shows loss of nuclear ATRX protein in tumor cells. In **(B)** and **(D)**, benign endothelial cells (arrowheads) served as positive immunostaining controls. Scale bars, 30 μ m.